Rheumatic Fever Echo Manifestations

- Early
 - Mitral regurgitation
 - Aortic insufficiency
 - Tricuspid regurgitation
 - Pericardial Effusion
- Late
 - Mitral stenosis
 - Aortic stenosis and calcification
 - Tricuspid stenosis
 - LVH, LVE
 - LAE

Chronic Rheumatic Fever Echo Appearance



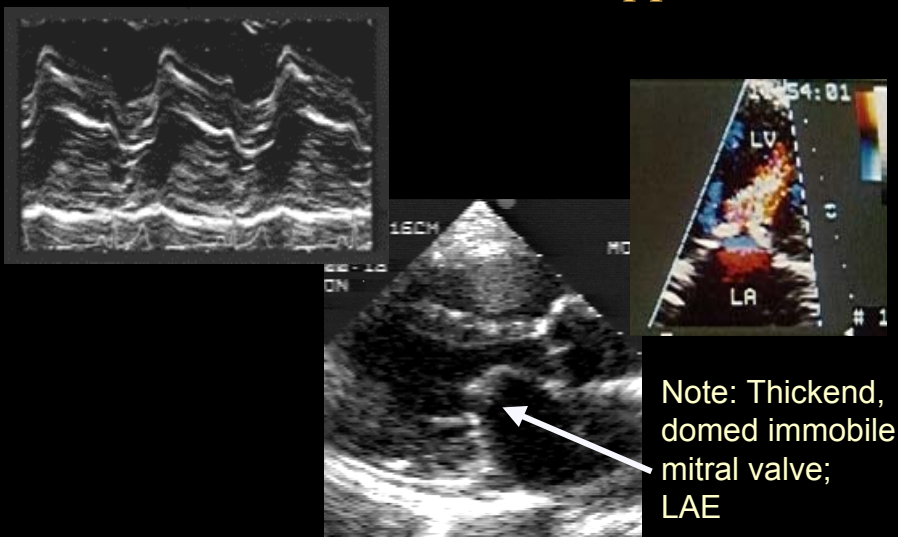

Source: Silverman, N H, [Pediatric Echocardiography](#), Williams & Wilkins, 1993